

sagemax.com

sagemax®



Sagemax experience

NexxZr T Multi  
micro-layered  
by Mücahit Öksüz



NexxZr T Multi micro-layered  
by Mücahit Öksüz

---

# Sagemax experience

Initial situation

---



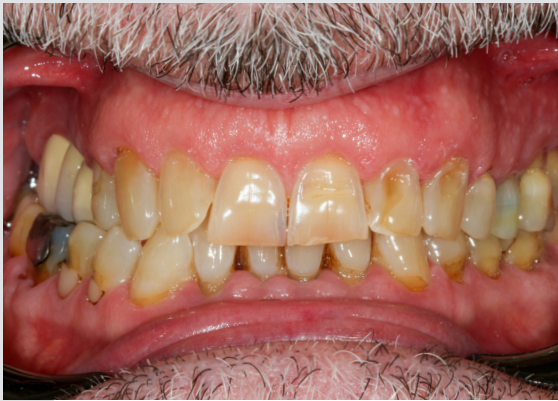

Heavily discolored and deformed anterior and posterior teeth in both the maxilla and mandible.



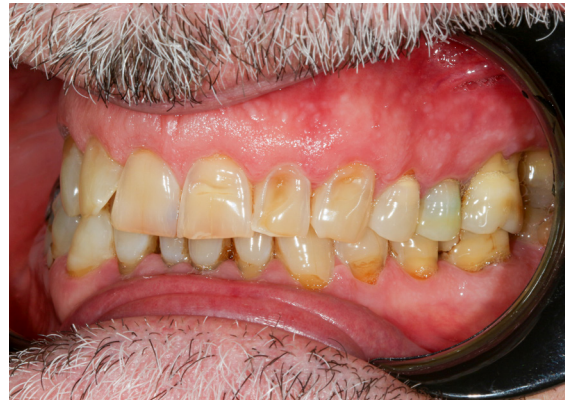

Patient's request: A new beautiful smile. Solution: Masking of teeth 14 - 25 and 36 - 46 with crowns.

Preparation

---



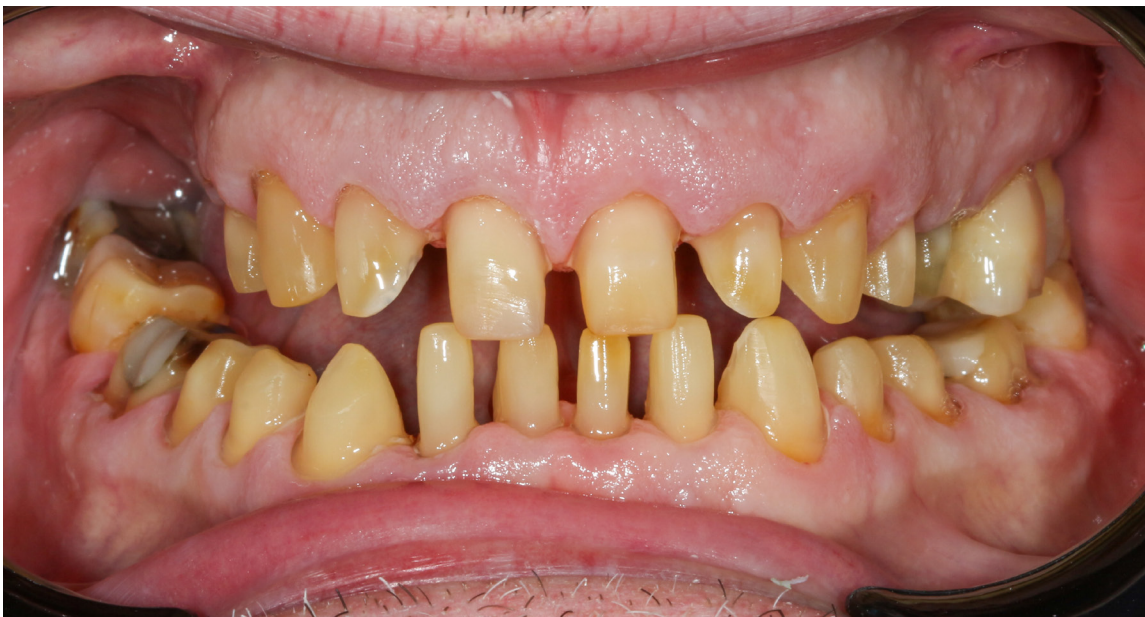

Finished preparation.

## Micro-layering with GC initial Zr-FS (Co. GC)



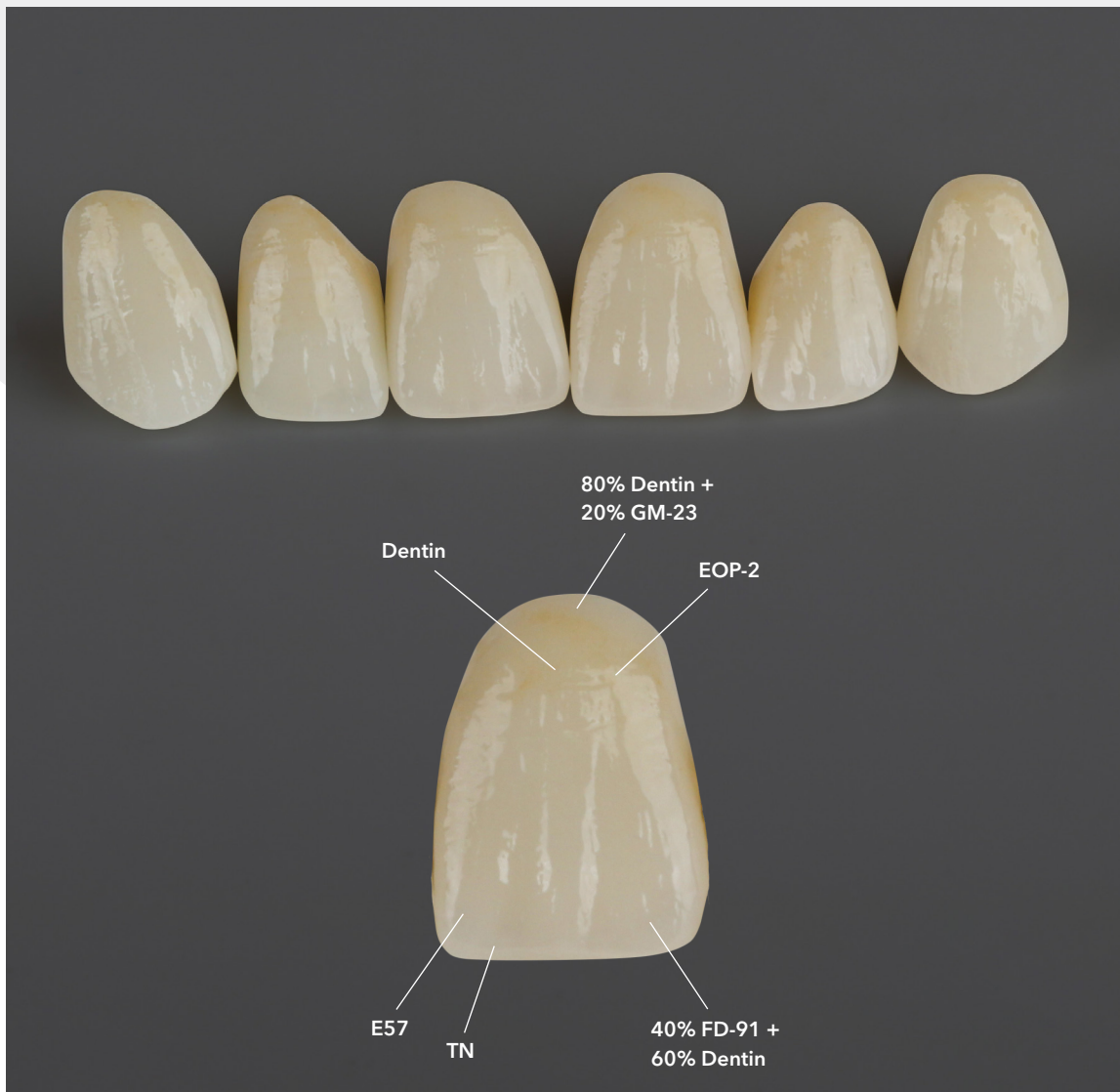

Design of the micro-layering. NexxZr T Multi B1 framework, layer thickness approx. 0.6 mm.



Finished NexxZr T Multi crowns.

## Final result



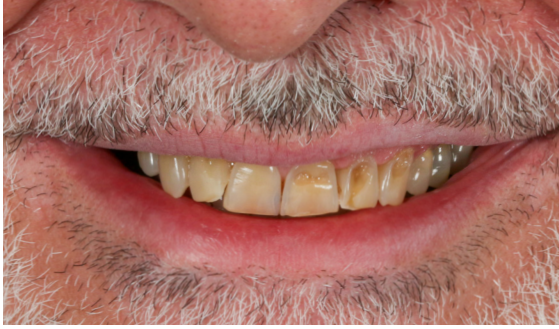

Before.



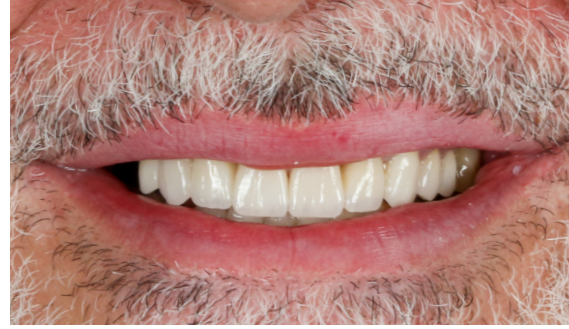

After.



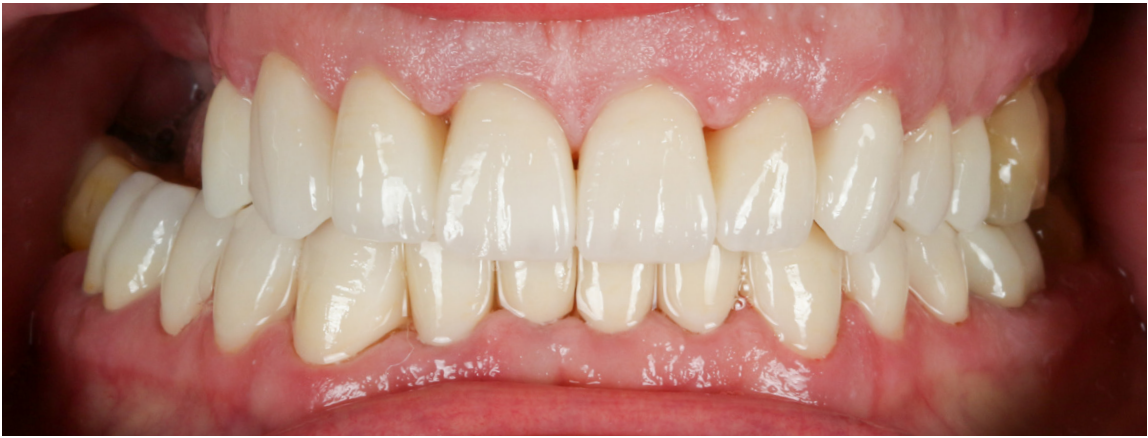

The final result looks excellent and the patient is overjoyed with his new smile.

### Dental designers



**Mücahit Öksüz**  
Dental Technician, Turkey

**f** Mücahit Öksüz  
**@** mucahitoksuzdentalstudio



**Dr. Burak Şahbazoğlu**  
Dentist, Turkey

[www.drshahbazoglu.com](http://www.drshahbazoglu.com)  
**f** drshahbazoglu  
**@** drshahbazoglu

Contact us  
[info@sagemax.com](mailto:info@sagemax.com)

[sagemax.com](http://sagemax.com)

Follow us  
[@sagemax.official](https://www.instagram.com/sagemax.official)

